RESEARCH

Long-term Survival Rate and Clinical Quality of Individually Layered Indirect Composite Restorations in Adolescents and Young Adults

Britta Hahn^a / Alina-Kathrin Holst^b / Annette Ilse^c / Imme Haubitz^d / Karl Halbleib^e / Norbert Krämer^f / Gabriel Krastl^g / Sebastian Soliman^h

Purpose: To evaluate the survival and clinical quality of individually layered indirect composite restorations (ICRs) in the mixed and permanent dentition at two study centers.

Materials and Methods: A total of 155 adhesively cemented ICRs in 34 participants (aged 6 to 50 years and treated between 2008 and 2018) were evaluated for survival and clinical quality. All were individually layered restorations fabricated from laboratory sculptable composites by a specialized dental technician. Two calibrated independent investigators examined and graded each restoration as success, survival with repair, or failure based on the FDI criteria. The marginal quality and gap width of the restorations were analyzed by scanning electron microscopy. The periodontal health of treated teeth (TT) was evaluated in comparison with that of unrestored control teeth (CT) by measuring the pocket depth (PD), clinical attachment level (CAL), sulcus bleeding index (SBI), and the modified Turesky Plaque Index (TPI). A serial t-test (p <0.05) was used for statistical analysis of periodontal parameters. Success and functional survival rates were calculated using the Kaplan–Meier method.

Results: Molar incisor hypomineralization (MIH) was the most common indication for treatment (41%). The median age at treatment was 14.9 years (68%-CI: 7.7–29.5). The median service time of the restorations was 5.7 ± 3.4 years. 132 restorations were classified as a success, 21 as survival with repair, and 1 as a failure. The success rates at 1, 5, and 10 years were 95.4%, 87.4%, and 78.8%, respectively, and the corresponding functional survival rates were 100.0%, 98.9%, and 98.9%. The clinical quality, encompassing esthetic, functional, and biological criteria, was rated as excellent or good in over 90%. Periodontal response, however, was the only criterion showing worse results since restored teeth (TPI = 1.9) had significantly more plaque than CT (TPI = 1.7; p = 0.0001). No significant differences were observed in PD, CAL, or SBI. The mean marginal gap width was 135.7 μ m and 63.8% of the restorations had perfect margins.

Conclusion: ICRs are suitable for minimally invasive restoration of large tooth structure defects in the developing dentition of children and adolescents and for long-term temporary restoration of the adult dentition.

Keywords: adolescent dentition, adult dentition, clinical quality parameters, indirect composite restorations, qualitative margin analysis, survival

J Adhes Dent 2024; 26: 263–274. doi: 10.3290/j.jad.b5825410 Submitted for publication on: 11.07.2024; accepted for publication on: 27.09.2024

The demand for indirect composite restorations (ICRs) has increased significantly in recent years.⁵⁴ These restorations can be fabricated manually with sculptable light-curing com-

posites or by using the CAD/CAM fabrication process. Although their short-term success and survival rates are slightly lower than those of silicate ceramics, some studies have reported

- ^a Dentist, Department of Conservative Dentistry and Periodontology, University Hospital of Würzburg, Germany. Wrote the manuscript, performed treatments in study center 1, supervised clinical examinations and SEM analysis.
- b Dentist, Department of Conservative Dentistry and Periodontology, University Hospital of Würzburg, Germany. Performed clinical examinations and SEM analysis for a doctoral degree.
- ^c Private dental practice for Paediatric and Adolescent Dentistry, Frankfurter Str. 32, 65830 Kriftel, Germany. Performed treatments in study center 2.
- d Biometrician, Department of Conservative Dentistry and Periodontology, University Hospital of Würzburg, Germany. Consulted on and performed statistical evaluation.
- Dental Technician, Department of Conservative Dentistry and Periodontology, University Hospital of Würzburg, Germany. Manufactured all restorations.

- f Head of the Department of Pediatric Dentistry, University Hospital Gießen, Department of Paediatric Dentistry, University Hospital of Gießen, Germany. Contributed substantially to the protocol and the manuscript.
- 9 Chairman, Department of Conservative Dentistry and Periodontology, University Hospital Würzburg, Germany. Contributed substantially to the manuscript, performed treatments in study center 1.
- ^h Dentist, Department of Conservative Dentistry and Periodontology, University Hospital of Würzburg, Germany. Idea, performed treatments in study center 1, contributed substantially to the manuscript.

Correspondence: Britta Hahn, Department of Conservative Dentistry and Periodontology, University Hospital of Würzburg, Pleicherwall 2, 97070 Würzburg, Germany. Tel: 0049 931 201 74872; Fax: 0049 931 201 72400; e-mail: Hahn_B1@ukw.de

doi: 10.3290/j.jad.b5825410

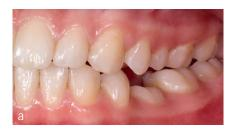

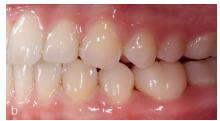

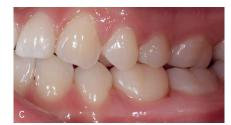

Fig 1 Non-invasive restoration of persistent primary tooth 75 in an adolescent female. (a) Initial situation following fixed orthodontic treatment. (b) Situation immediately after restoration. (c) Situation at 3.5-year follow-up.

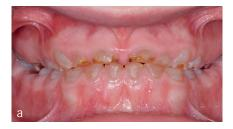

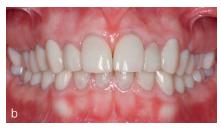

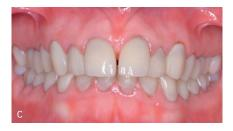

Fig 2 Minimally invasive full-mouth rehabilitation in an adolescent female with dentinogenesis imperfecta. (a) Initial situation. (b) Situation after bite raising and restoration with ICRs. (c) Situation at 5.5-year follow-up.

comparable rates.^{8,19,39} While conclusive data on the longevity of ICRs are still lacking, the longevity of ceramic restorations can be considered clinically proven.⁴⁹

All-ceramic restorations are more wear- and fracture-resistant^{1,6,63} and less prone to plaque retention than ICRs.¹¹ Longterm studies have shown that the most common cause of failure is secondary caries for ICRs and fracture for indirect ceramic restorations.⁵⁷ Compared to ceramic restorations, ICRs offer the advantage of having a greater fatigue resistance and higher loadbearing capacity despite a comparable or thinner minimum layer thickness. 40,41,52 This allows optimal preservation of dental hard tissue even under unfavorable conditions such as limited space.^{20,26,55,59,60} Some sculptable indirect composite resins are preheated in an oven to reduce their residual monomer content and enhance their conversion rate and physical properties. 46 To increase the fracture strength of both individually layered and CAD/CAM composite restorations even further, glass fibers can be integrated. 43,50,51 Due to their reduced resistance to abrasion,¹⁵ ICRs do not interfere with the proper eruption and position of young teeth. In addition, composites can be integrated into orthodontic treatment regimens with relative ease, and composite surfaces are more conducive to adhesive bonding of orthodontic elements than ceramic surfaces. 7,28 This suggests that ICRs may be indicated in significantly younger patients than indirect ceramic restorations. This assumption is based on the results of a clinical study35 involving a young female who underwent full-mouth rehabilitation with adhesively cemented allceramic restorations for amelogenesis imperfecta at the age of 12. Given the patient's young age, the authors attempted to minimize the amount of tooth preparation and maintain the recommended minimum occlusal layer thickness. However, subsequent grinding measures likely resulted in violation of the minimum layer thickness as this patient had the highest number of fractured ceramic restorations. Nevertheless, they reported survival rates of 99% after 5 years and 91% after 10 years for all-ceramic restorations in patients with non-carious defects.

In adults, permanent all-ceramic restorations may also be contraindicated or associated with risks in certain cases, such as bite raising. When planning to increase the vertical dimension of occlusion (VDO), composite restorations must be used as long-term temporaries to test the compatibility of the planned occlusal changes over an extended period of time, ie, for diagnostic provisionalization.²⁴ Indirect composite restorations are a useful minimally invasive or non-invasive long-term temporary solution in these situations.^{15,24}

However, indirect sculptable composites also have disadvantages, such as the inclusion of small air bubbles during layering, a lower wear resistance, a higher residual monomer content, and increased water absorption compared to restorations fabricated with industrially polymerized CAD/CAM materials.^{2,3,44,45,47}

To date, the majority of data on restorations made with sculptable laboratory composite materials are from short-term observational studies, and only two studies have reported long-term outcomes 5 and 10 years after restoration placement, respectively.^{5,20,21,27} These include a clinical follow-up study of laboratory-fabricated ICRs in children and adolescents with non-carious tooth structure defects due to conditions such as molar incisor hypomineralization (MIH), amelogenesis imperfecta, and dentinogenesis imperfecta, which showed that all 34 ICRs placed in a total of eight young patients aged 6 to

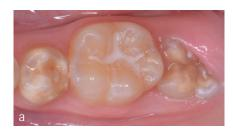

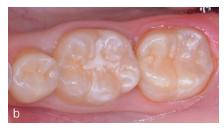

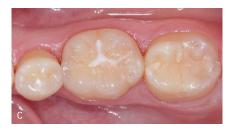

Fig 3 Adolescent male with molar incisor hypomineralization (MIH). (a) Initial situation with view of tooth 35, tooth 37 with partial MIH before completion of eruption. (b) Situation after restoration of tooth 35 with a partial composite crown and of tooth 37 with a composite resin inlay. (c) Situation at 4.5-year follow-up.

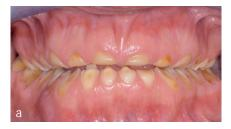

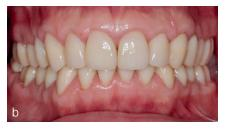

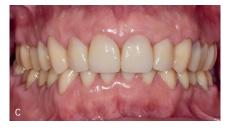

Fig 4 Diagnostic provisionalization with long-term temporary ICRs for bite raising in a 31-year-old male with erosive tooth structure loss. (a) Initial situation. (b) Situation after bite elevation with ICRs. (c) Situation at 3.5-year follow-up.

15 years were still functional after observation periods ranging from 2 months to 2 years. ²⁰ The fabrication process for laboratory-made ICRs is quite complex and requires a high level of dental technology and expertise, which may explain the lack of available data and low rates of use of these restorations.

For severely worn or decayed deciduous teeth, prefabricated stainless-steel crowns have been used as a cost-effective and well-accepted treatment option,⁵⁸ also for restoring adolescent dentition.^{10,62} They are reported to have a high survival rate (95% at 3 years).⁶² Their disadvantages are poor esthetics and poorer marginal fit compared to individually made crowns.³⁶

The objective of this two-center observational study was to evaluate the quality and longevity of individually layered, ICRs in teeth with non-caries-related structural defects (including MIH) over a 10-year observation period. The research hypothesis was that the survival rate of ICRs is not lower than those of all-ceramic restorations and prefabricated stainless-steel crowns mentioned above. 35,62

MATERIALS AND METHODS

Treatment Regimen

The indications for the ICRs in the mixed and permanent dentition can be divided into four indication groups (Figs 1–4):

- I. Persistent primary teeth with infraocclusion
- II. Congenital structural anomalies
 - a. Amelogenesis imperfecta, dentinogenesis imperfecta
- III. Acquired structural anomalies
 - a. Molar incisor hypomineralization (MIH)

IV. Long-term temporary restoration

a. Diagnostic provisionalization in VDO elevation due to erosion or abrasion, for example

All participants included in this study had one of these indications and were treated by clinicians specializing in restorative dentistry (n = 12 operators in study center 1; n = 1 operator in study center 2). All preparations had a rounded shoulder margin design. In cases of MIH tooth preparation was extended into sound hard tissue. In cases of persistent primary teeth with infraocclusion, dental erosion, hypomaturated amelogenesis imperfecta and dentinogenesis imperfecta tooth preparation was limited to smoothing the occlusal relief to preserve as much enamel as possible. All restorations were airborne-particle abraded (50 µm alumina, 1.5 bar) and luted using either light-curing flowable composite (Tetric Evo Flow, Ivoclar Vivadent, Schaan, Liechtenstein) if the maximum layer thickness of the restoration was ≤1.5 mm or dual-curing composite cement (Multilink, Ivoclar Vivadent, Schaan, Liechtenstein) if the restoration layer thickness was greater than 1.5 mm.

All restorations were fabricated with microfilled composite (SR Adoro, Ivoclar Vivadent; dimethacrylate: 17–19 wt%, filler content: 64–65 wt%, silica particle size 10–100 nm)³⁴ individually layered using a variety of dentin, effect and enamel materials, and resin shades in the dental laboratory by a dental technician with specialized training in this type of restoration. When technically feasible, the restorations were additionally reinforced with glass fibers (Stick Net, GC Europe, Leuven, Belgium), which were placed evenly on the occlusal cavity floor and subsequently infiltrated with a liner (SR Adoro Liner, Ivoclar Vivadent).

doi: 10.3290/j.jad.b5825410

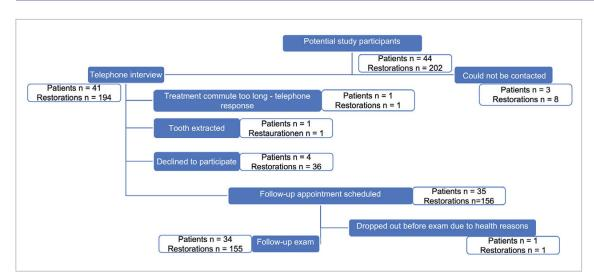

Fig 5 Flow chart of the inclusion and exclusion process, including the number of patients and restored teeth per subgroup.

Study Design and Participants

The study protocol was approved by the local ethics committee (reference number: 38/19-me) on August 26, 2019. All subjects who received ICRs at the study centers (center 1: Department of Restorative Dentistry and Periodontology, University Hospital Würzburg, Germany; center 2: private dental practice for pediatric and adolescent dentistry, Dr. A. Ilse, Germany) between 2008 and 2018 and were aged between 6 and 50 years at the time of restoration, were eligible for recruitment. A total of 44 eligible subjects with 203 ICR-treated teeth were identified by retrospective medical records review, and the authors attempted to contact each one by phone or mail. Of the 44 eligible subjects, three could not be contacted, four refused to participate without giving a reason, two could only be interviewed by phone because they had either moved out of the area (n = 1)or had lost the affected tooth (n = 1). The remaining 35 were scheduled for a study visit, but one dropped out prematurely due to hospitalization. The remaining 34 participants (study group) gave their written informed consent, and their 155 ICRs were clinically evaluated (n = 25 inlays, n = 43 partial crowns, n = 87 crowns). The flow chart in Figure 5 summarizes the inclusion and exclusion process and indicates the number of participants and ICRs in each subgroup.

Clinical Examination

Study visits for all 34 participants (study center 1: n = 25, study center 2: n = 9) were scheduled between 10/2019 and 10/2020. The standardized visit consisted of (1) a description of the study aims and procedures and obtaining informed consent; (2) patient history and documentation of treatment indication; (3) intraoral examination; (4) assessment of periodontal parameters; (5) professional tooth cleaning and oral hygiene instruction; (6) clinical quality grading of the ICRs according to the FDI criteria³⁰; (7) standardized intraoral photographic documentation (Canon EOS 80D, SIGMA ring flash, TAMRON 90 mm macro lens); and (8) preparation of a partial silicone impression

(Honigum, DMG, Hamburg, Germany) for later assessment of marginal quality by scanning electron microscopy (SEM). In subjects with multiple ICRs, the restoration to be analyzed was arbitrarily selected. A retraction cord (Ultrapak CleanCut, Ultradent Products, South Jordan, UT, USA) was used to facilitate visualization of subgingival margins.

The clinical outcome of each restoration was evaluated by two calibrated examiners equipped with a conventional diagnostic light and diagnostic probes based on the following periodontal parameters: (1) pocket probing depth (PPD) and (2) clinical attachment level (CAL), (3) sulcus bleeding index (SBI), and (4) Turesky's modification of the Quigley–Hein plaque index (TPI). PPD and CAL measurements were obtained using a manual periodontal probe (#CP-12, Hu-Friedy; Chicago, IL, USA). Each periodontal parameter was recorded at six sites per treated tooth (TT) and control tooth (CT). A control tooth was defined as the first untreated tooth distal to the treated tooth in the same quadrant. If no distal tooth was available, the mesial tooth served as the control tooth. In full-mouth rehabilitation, no control tooth was available.

Outcome Definition

Failure (F) was defined as total decementation and/or irreparable damage to the restoration. Success (S) was defined as retention of the intact restoration in situ without failure. Survival with repair (SR) was defined as a less damaging event such as chipping, secondary caries, decementation, and/or the need for interproximal shape correction. In the case of SR, the reason for failure and the type of repair performed were documented in the patient records.

SEM Analysis

For SEM analysis of the buccal/vestibular and oral/lingual/palatal sites, one randomly selected restoration per subject (n = 29) was replicated with epoxy resin (RenCast CW 2215/Ren HY 5162, Gößl Pfaff, Karlskron, Germany). The epoxy resin was

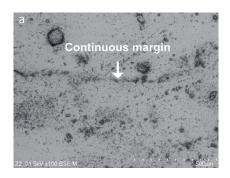

Fig 6 Representative SEM images of the five marginal quality outcomes: (a) continuous margin, (b) positive step, (c) negative step, (d) marginal gap, and (e) marginal fracture.

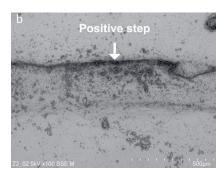



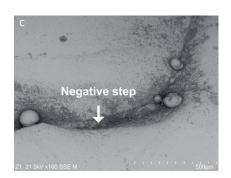

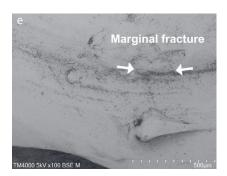

mixed according to the manufacturer's instructions and poured into the silicone impressions mentioned earlier. After 24 h of storage in an incubator (Memmert, Schwabach, Germany) at 37°C, these cured replicas were sputter-coated with gold in a sputter coater (EMITECH K550 Emitech, Taunusstein, Germany). Marginal gap width was measured as the distance between the restoration margin and the cavity margin. Marginal quality was assessed based on the percentage of continuous margins, positive steps, negative steps, marginal gaps, and marginal fractures using a tabletop scanning electron microscope (Hitachi TM4000Plus) at 100× to 1,000× magnification. Results for each quality outcome variable were expressed as a percentage of total margin length. Examples of the five marginal quality outcomes are shown in Figure 6a–e.

Statistical Analysis

For descriptive analysis of the continuous variables, the data set was characterized by the number of non-missing values, mean, standard deviation, median, 68%-confidence interval (68% CI), minimum, and maximum values.

The overall and functional survival rate of the indirect composite resin restorations, expressed as 1-, 5-, and 10-year survival rates, were calculated using the Kaplan–Meier method. Overall survival includes all restorations that did not receive or were not in need of repair. Functional survival includes all restorations that incurred an event requiring repair during their time of service.

The differences in the periodontal parameters PD, CAL, SBI, and TPI between the test and CT were evaluated using a serial t-test, considering the intra-individual correlation. A probit model with Lilliefors limits was used to test the data for Gaussian normal distribution. The significance level was set at α = 0.05.

RESULTS

General Data

Thirty-four of 44 eligible participants treated at the two study centers from 2008 to 2018 were included in this retrospective study (Fig 2), yielding an overall recall rate of 77% (34/44). At the time of restorative treatment, the 34 participants (20 female, 14 male) had a mean age of 18.7 ± 12.8 years (median 14.9 years). They were followed for a mean of 5.7 ± 3.4 years (min 1.4 years, max 11.8 years).

Table 1 shows the composition of the study population by treatment indication and age. MIH was the most common indication for ICRs. Indication groups I to III consisted of adolescents, and group IV consisted of adults.

Of the 155 ICRs studied, 114 (73.5%) were cemented with dual-cure composites and 41 (26.5%) were cemented with flowable light-cure-only composites.

Survival Analysis

The ICRs were observed for an average of 5.7 years. The results of the Kaplan–Meier analysis of success (S) and functional survival (FS) of the ICRs are presented in Figure 7. The K-M estimates for success (S) and FS at 1, 5, and 10 years were 95.4%, 87.4%, and 78.8% (S) and 100%, 98.9%, and 98.9% (FS), respectively.

Failure Analysis

Figure 8 shows the relative failure rates and causes of failure. Of the 155 ICRs studied, 133 were classified as success (S), 21 as survival with repair (SR), and one as failure (F). During the followup period, 22 ICRs (SR + F) developed problems. Twenty-one were minor failures that could be repaired; these restorations

doi: 10.3290/j.jad.b5825410

Table 1 Mean age of study subjects (n = 34) at the time of treatment by indication group (I-IV)

				Age at treatment	
	Indication	n	%	Mean	SD
I	Persistent primary teeth/infraocclusion	10	29.41	18.15	4.86
II	Congenital structural anomalies: Amelogenesis imperfecta, dentinogenesis imperfecta	4	11.76	14.48	7.02
Ш	Acquired structural anomalies: Molar incisor hypomineralization	14	41.18	9.78	3.11
IV	Long-term temporary restoration Due to erosion, abrasion	6	17.65	42.97	6.68

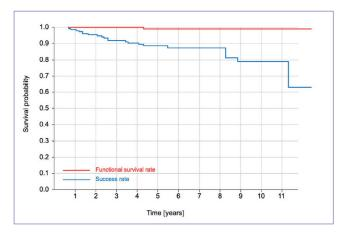

Fig 7 Kaplan–Meier graphs of functional survival and success for all restorations (n = 155). The functional survival rate was 100.0% after 1 year, 98.9% after 5 years, and 98.9% after 10 years. The success rate was 95.4% after 1 year, 87.4% after 5 years, and 78.8% after 10 years.

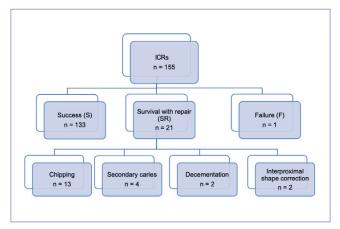

Fig 8 Detailed failure analysis of the 155 ICRs evaluated in this study.

remained in place and were classified as SR. The most common cause of failure was chipping (n=13), followed by secondary caries (n=4), decementation (n=2), and interproximal shape correction (n=2). One restoration was a total failure (F) due to secondary caries and was lost to follow-up. Clinical examples of success, survival with repair, and failure are shown in Figure 9a–c.

Analysis of Periodontal Data

Overall, oral hygiene was very good in the study population (n = 34). The mean plaque score in the maxillary anterior region was 1.58 ± 0.61 (min 0.47, max 3.33, median 1.5) with a 68% CI of 1.18 to 2.12.

The results of the descriptive data analysis for PD, CAL, SBI, and TPI are presented in Table 2. There was no significant difference in the observed mean PD and CAL values between the test and CT (serial t-test; PD: p = 0.058; CAL: p = 0.15), and all values were within the physiological range. Similarly, there was no significant difference in SBI between TT and CT (p = 0.62).

However, TT showed significantly higher plaque indices than CT (p = 0.001).

Analysis of Clinical Examination Data

Of the 155 restorations included in the study, 154 were evaluated for clinical quality according to the FDI criteria (Table 3).³¹ One restoration was lost to follow-up due to failure (secondary caries) and was therefore excluded from the analysis. The clinical quality of the restorations was predominantly excellent, good, and satisfactory. In terms of esthetic, functional, and biological criteria, the restorations exhibited the typical quality issues associated with composite materials, such as a tendency to lose surface gloss, surface discoloration, and increased wear compared to dental hard tissue.

SEM Analysis

The results of the descriptive data analysis are presented in Table 4. The mean gap width was $135.66 \pm 126.69 \, \mu m$ and the

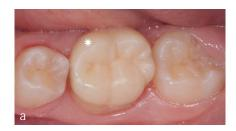

Fig 9a ICR on tooth 36 remained fully intact: Success (S).

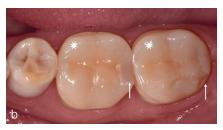

Fig 9b ICRs on teeth 36 and 37 required proximal shape correction (contact point creation) and repair after a chipping fracture, respectively: Survival with repair (SR).

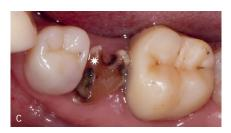

Fig 9c ICR on tooth 35 was lost due to secondary caries: Failure (F).

percentage of restorations with perfect margins was $63.85 \pm 26.86\%$. Table 5 shows the results for the four indication groups. There were significant differences between all indication groups for the marginal quality criteria "continuous margin" and "positive step" (p <0.05). All other marginal quality criteria were not statistically different between the four indication groups (p >0.05).

DISCUSSION

This two-center observational study is the follow-up project to a short-term case series previously published by our working group. ²⁰ In addition to participants from our university policlinic, participants from a private practice for pediatric dentistry were also included in the present study, increasing the sample size to 34 subjects with 155 restorations and a mean observation period of 5.7 years (max. 11.8 years). In the present study, the survival and success rates for ICRs were 98.9% and 78.8%, respectively. Therefore, the ICRs evaluated in this study achieved similar or better success and survival rates than those in comparable studies, ^{5,13,14,20,21,56} reflecting the advances in dentin bonding agents and composite resins over the years.

Fennis and others²¹ reported 5-year success and survival rates for small Class II indirect composite cusp restorations of 85.7% and 87%, respectively. Data by Barabanti et al⁵ showed 10-year success rates of 91% to 94% with a 100% survival rate. The discrepancy between these and our results is likely due to the fact that Barabanti's group consistently adhered to the recommended minimum restoration thickness of 2 mm for Class I and II inlays/onlays in their study, whereas in the present study we deliberately went below the manufacturer's recommended minimum layer thickness. The recommended minimum layer thickness for SR Adoro is 1.5 to 2.0 mm in the occlusal loadbearing area according to the user manual.³⁴ Therefore, it is not surprising that our success and survival rates were somewhat lower than those reported by Barabanti et al.⁵ Another explanation may be given by the findings of Fan et al. 18 who demonstrated that the risk of failure increased with the size of the restoration, as restorations in the present study were predominantly large but flat. Nevertheless, the data show that the ICRs studied are high-quality, minimally invasive restorations

Table 2 Descriptive data analysis for PD, CAL, SBI, and TPI of TT and CT

PD (mm)	Mean	Dispersion between subjects	Dispersion within a subject	p-value	
TT	1.81	- 0.30	0.045	0.058	
СТ	1.87	0.30	0.045	0.058	
CAL (mm)					
TT	1.92	0.226	0.002	0.15	
СТ	1.88	0.336	0.062	0.15	
SBI (0-5)					
TT	0.19	0.042	0.001	0.62	
СТ	0.18	0.043	0.061	0.62	
TPI (0-5)					
TT	1.89	0.251	0.170	0.0001***	
СТ	1.69	0.351	0.179	0.0001***	

n = 30 subjects, n = 52 pairs of test and control teeth. p from serial t-test, p < 0.0001 is indicated with asterisks (***). Abbreviation: TT = Treated teeth, CT = Control teeth, PD = Pocket depth,

CAL = Clinical attachment level, SBI = Sulcus bleeding index, TPI = Turesky Plaque Index

with high survival and success rates, and that they are particularly well suited for long-term temporization in children and adolescents to bridge the gap until they are old enough for definitive (all-ceramic) restorations.

The survival rate of the present ICRs after 10 years was higher than that of all-ceramic restorations by Klink and others in the treatment of non-carious defects (98.9% vs 91.4%).³⁵ This can be attributed to the fact that most defects could be repaired in the present case series, whereas irreparable fractures of the restorations occurred more frequently in the other study.

The survival rate of ICRs exceeds that of stainless-steel crowns²⁷ after a period of 3 years (100% vs 95%). Therefore, the research hypothesis was accepted. In the present study, almost all restorations (n = 21) experiencing adverse events such as chipping, secondary caries, decementation, and shape

Table 3 FDI criteria for clinical evaluation of 154 ICRs in 34 subjects (one ICR lost to follow-up due to "failure" was excluded from the analysis)

FDI criteria		(1)	(2)	(3)		(4)	(5)	
		Excellent	Good	Sufficient	(1) – (3)	Unsatisfactory	Poor	(4) – (5)
Esthetic parameters	Surface luster	99 (64.3%)	48 (31.2%)	7 (4.5%)	154 (100%)	0 (0%)	0 (0%)	0 (0%)
	Surface staining	89 (57.8%)	56 (36.4%)	7 (4.5%)	152 (98.7%)	2 (1.3%)	0 (0%)	2 (1.3%)
	Color stability/ translucency	137 (89.0%)	13 (8.4%)	4 (2.6%)	154 (100%)	0 (0%)	0 (0%)	0 (0%)
	Anatomic form	137 (89.0%)	10 (6.5%)	5 (3.2%)	152 (98.7%)	2 (1.3%)	0 (0%)	2 (1.3%)
Functional parameters	Fracture and retention	145 (94.2%)	2 (1.30%)	4 (2.6%)	151 (97.1%)	3 (2.0%)	0 (0%)	3 (2.0%)
	Marginal adaptation	103 (66.9%)	37 (24.0%)	14 (9.1%)	154 (100%)	0 (0%)	0 (0%)	0 (0%)
	Wear	71 (46.1%)	68 (44.2%)	15 (9.7%)	154 (100%)	0 (0%)	0 (0%)	0 (0%)
	Participant's opinion	121 (78.6%)	32 (20.8%)	1 (0.6%)	154 (100%)	0 (0%)	0 (0%)	0 (0%)
Biological parameters	Postoperative hypersensitivity	148 (96.10%)	6 (3.90%)	0 (0%)	154 (100%)	0 (0%)	0 (0%)	0 (0%)
	Caries, erosion, abfraction	140 (90.9%)	6 (3.9%)	6 (3.9%)	152 (98.7%)	2 (1.3%)	0 (0%)	2 (1.3%)
	Periodontal response	7 (4.6%)	104 (67.5%)	39 (25.3%)	150 (97.4%)	4 (2.6%)	0 (0%)	4 (2.6%)
	Integrity/ cleanability	150 (97.4%)	4 (2.6%)	0 (0%)	154 (100%)	0 (0%)	0 (0%)	0 (0%)

Table 4 Descriptive analysis of SEM data for total length, mean gap width [μm] and marginal qualities "continuous margin," "positive step," "negative step," "marginal gap," "marginal fracture," and "not applicable" [%]

	n	Mean	SD	Median	689	%−CI	Min	Max
Total length [μm]	29	10608.87	4643.19	10796.02	5336.41	15957.24	2659.70	16962
Mean gap width [μm]	29	135.66	126.69	88.99	51.15	198.03	36.78	584.80
Continuous margin [%]	29	63.85	26.86	68.60	37.07	92.24	0	100
Positive step [%]	29	25.44	27.40	22.11	0	54.22	0	100
Negative step [%]	29	4.90	9.32	0	0	9.95	0	36.56
Marginal gap [%]	29	1.30	2.37	0	0	3.40	0	9.43
Marginal fracture [%]	29	4.51	6.74	1.96	0	9.53	0	27.76
Not applicable [%]	29	22.66	18.11	20.85	5.47	40.58	0	79.65

correction were saved by intraoral repair and maintenance, and only one restoration failure occurred during the entire observation period.

It is important to note that permanent teeth continue to elongate after all permanent teeth have erupted, also referred

to as posteruptive elongation.^{32,33} In children and adolescents, especially those with a structurally compromised dentition, early crowning results in supragingival displacement of the restoration margins over time. In addition to esthetic problems, this can lead to tooth hypersensitivity and the need for subse-

quent retreatment. This can be avoided with our minimally invasive approach.

The microfilled composite resin used in this study showed an increased loss of surface luster over time compared to natural enamel. This resulted in increased plaque accumulation and discoloration compared to natural enamel. However, increased plaque accumulation did not lead to gingivitis in our study population. When gingivitis did occur, it was likely due to patient-related factors rather than restoration-related factors (see TPI and SBI values in test vs CT).

Surface discoloration and surface roughness were generally not an esthetic concern and were easily removed by simple polishing with aluminum oxide brushes or professional tooth cleaning. Loss of surface luster, increased plaque accumulation, and lower wear resistance⁶³ are common disadvantages of composite materials, affecting both sculptable and industrial composites. 4,9,29,38 Although ceramic materials are superior to composites in this regard, they are more brittle and prone to fracture. When used to fabricate thin restorations, they are inferior to composites in this application.^{41,52} However, newer short-term data showed promising results for ultrathin occlusal veneers made of lithium disilicate.⁵³ In this study, higher complication rates were observed with ICRs. It remains to be seen how ceramic restorations will perform in the long term when the recommended minimum layer thickness is not achieved and in the indications treated in the case series presented here.

The present study population consisted of participants from a university hospital and an independent private practice specializing in pediatric dentistry. Therefore, we believe that the data are representative. The participants' general oral hygiene, as measured by the Turesky Plaque Index (TPI mean score 1.58 ± 0.61) score for the maxillary anterior teeth, was predominantly good.

The recall rate of 77% was relatively high, especially considering the retrospective nature of the follow-up.

The marginal quality analysis showed that 63.85% of the restorations had perfect margins. The proportion of marginal gaps or marginal defects requiring repair was low.

The mean gap width was $135.66 \pm 126.69 \, \mu m$ (median: $89 \, \mu m$), which is within the range of widths reported in other studies. 22,23,25,37,42,48 Since the largest gap widths tended to occur in older restorations, we speculate that wear of the thin margins (eg, due to later polishing) increased the distance between the restoration margin and the preparation margin. Nevertheless, the gap was usually still completely filled with luting composite. However, these results must be interpreted with caution because only 29 of the 34 teeth had supragingival margins accessible for examination (buccal/vestibular and oral/lingual/palatal sites).

One disadvantage of this retrospective study is that there is no control group due to the retrospective design. In addition, the restorations were placed for different indications, which makes it difficult to compare them. During the statistical analysis, we performed group comparisons between subjects with MIH (indication group III) and subjects without MIH (indication groups I, II, and IV). Due to the different group sizes and small number of cases, no difference in survival and clinical quality was found between the two groups. Therefore, the re-

Table 5 Descriptive analysis of SEM data of the indication groups (I–IV) for total length, mean gap width $[\mu m]$ and marginal qualities "continuous margin," "positive step," "negative step," "marginal gap," "marginal fracture," and "not applicable" [%]

' '						
	Indication	n	Mean	SD	p_{kw}	
Total length	1	7	10278.64	4747.67	0.95	
[µm]	II	3	10361.20	6677.84	_	
	III	13	11098.02	4037.74	_	
	IV	6	10058.17	5961.75		
Mean gap	1	6	105.08	74.00	0.87	
width [μm]	II	2	77.87	15.72	_	
	III	10	184.31	174.75	_	
	IV	5	98.17	43.86		
Continuous	1	7	72.23	14.24	0.023*	
margin [%]	II	3	90.37	14.41	_	
	III	13	48.24	24.92	_	
	IV	6	74.63	30.47		
Positive	1	7	20.82	19.17	0.050*	
step [%]	II	3	4.95	8.58	-	
	III	13	38.94	31.28		
	IV	6	11.83	20.19		
Negative	1	7	1.24	2.14	0.19	
step [%]	II	3	0.00	0.00	_	
	III	13	8.57	11.72	_	
	IV	6	3.69	9.03		
Marginal	1	7	1.30	1.78	0.95	
gap [%]	Ш	3	1.30	2.25	_	
	III	13	1.68	3.15	_	
	IV	6	0.47	0.68		
Marginal	1	7	4.41	7.08	0.61	
fracture [%]	II	3	3.38	3.76	_	
	III	13	2.58	3.32	_	
	IV	6	9.39	11.10		
Not	1	7	28.17	25.37	0.83	
applicable [%]	П	3	16.15	9.84	_	
[,0]	III	13	22.47	16.12	_	
	IV	6	19.91	17.99		

Indication I = Persistent primary teeth / infraocclusion

 $Indication \ II = Congenital\ structural\ anomalies: A melogenesis\ imperfecta, dentinogenesis\ imperfecta$

Indication III = Acquired structural anomalies: Molar incisor hypomineralization Indication IV = Long-term temporary restoration due to erosion, abrasion pkw from rank variance analysis according to Kruskal and Wallis, p < 0.05 is indicated with asterisk (*).

sults of these group comparisons have not been included in the results section. However, we believe that some findings are worth mentioning. MIH subjects had significantly more plaque (mean TPI score 2.1) than subjects of the other indication groups (mean TPI score 1.7), although the difference remained small and without pathological significance. This could be due to the significantly lower age of the MIH subjects compared to the other indication groups (see Table 1). The marginal quality in the MIH group was slightly, but still significantly, worse than that of the other indication groups. One explanation for this result could be that subjects with MIH are very young when they are treated. In addition, in many cases hypersensitivity made the treatment conditions more difficult. Based on the photographs taken of all restorations in this study, the authors can confirm that the restoration margins of all MIH participants were completely extended into sound enamel. Therefore, an insufficient adhesive bond to hypomineralized enamel as a confounding factor can be excluded.

Another limitation of the study is that ICRs have not been widely used in dentistry, probably due to their complex fabrication process. CAD/CAM technology is on the rise and will undoubtedly continue to push this particular type of restoration into the background because the CAD/CAM workflow is simply more time-efficient. However, as a university clinic with special expertise in the restorative treatment of non-caries-related tooth structure defects, we believe that individual layering is indicated in cases where thin margins are required and for anterior restorations where high esthetic expectations must be met by using a variety of materials with different translucencies.

CONCLUSIONS

The results of this retrospective study can be summarized as follows:

- The 1-, 5-, and 10-year success rates for ICRs are 95.4%, 87.4%, and 78.8%, respectively.
- FS rates at 1, 5, and 10 years were 100.0%, 98.9%, and 98.9%, respectively. When restorations with minor defects were successfully repaired, there were no subsequent defects.
- The clinical quality of the restorations was predominantly excellent to good. The restored teeth showed a slight tendency toward loss of surface gloss, surface discoloration, wear, and plaque accumulation.
- ICRs had no negative effect on periodontal health despite increased plaque accumulation.

We conclude that ICRs are suitable for minimally invasive restoration of large tooth structure defects in the developing dentition of children and adolescents and for long-term temporary restoration of the adult dentition.

Acknowledgments

This study was funded by the DGR²Z-GC-Grant.

REFERENCES

- Agarwal S, Gupta V, Srinkhala, Singh S, Saxena P, Marvaniya J. Fracture resistance of laboratory composite versus all-ceramic restorations in class II inlay cavity preparations: an in vitro study. Cureus 2023;15:e44711.
- Alamoush RA, Salim NA, Silikas N, Satterthwaite JD. Long-term hydrolytic stability of CAD/CAM composite blocks. Eur J Oral Sci 2022;130:e12834.

- Alamoush RA, Sung R, Satterthwaite JD, Silikas N. The effect of different storage media on the monomer elution and hardness of CAD/CAM composite blocks. Dent Mater 2021;37:1202–1213.
- Astvaldsdottir A, Dagerhamn J, van Dijken JW, Naimi-Akbar A, Sandborgh-Englund G, Tranaeus S, Nilsson M. Longevity of posterior resin composite restorations in adults – a systematic review. J Dent 2015;43:934–954.
- Barabanti N, Preti A, Vano M, Derchi G, Mangani F, Cerutti A. Indirect composite restorations luted with two different procedures: a ten years follow up clinical trial. J Clin Exp Dent 2015;7:e54–59.
- Bhanot S, Mahajan P, Bajaj N, Monga P, Sood A, Yadav R. Fracture resistance of lab composite versus all-ceramic restorations in class II inlay cavity preparations: an in vitro study. J Conserv Dent 2022;25:258–263.
- Borzangy S. Impact of surface treatment methods on bond strength of orthodontic brackets to indirect composite provisional restorations. J Contemp Dent Pract 2019;20:1412–1416.
- Bresser RA, Hofsteenge JW, Wieringa TH, Braun PG, Cune MS, Ozcan M, Gresnigt MMM. Clinical longevity of intracoronal restorations made of gold, lithium disilicate, leucite, and indirect resin composite: a systematic review and meta-analysis. Clin Oral Investig 2023;27:4877–4896.
- Busscher HJ, Rinastiti M, Siswomihardjo W, van der Mei HC. Biofilm formation on dental restorative and implant materials. J Dent Res 2010;89:657–665.
- Chaipattanawan N, Chompu-Inwai P, Nirunsittirat A, Phinyo P, Manmontri C. Longevity of stainless steel crowns as interim restorations on young permanent first molars that have undergone vital pulp therapy treatment in children and factors associated with their treatment failure: a retrospective study of up to 8.5 years. Int J Paediatr Dent 2022;32:925–937.
- Chan C, Weber H. Plaque retention on teeth restored with full-ceramic crowns: a comparative study. J Prosthet Dent 1986;56:666-671.
- Cheung GS, Lai SC, Ng RP. Fate of vital pulps beneath a metal-ceramic crown or a bridge retainer. Int Endod J 2005;38:521–530.
- Chrepa V, Konstantinidis I, Kotsakis GA, Mitsias ME. The survival of indirect composite resin onlays for the restoration of root filled teeth: a retrospective medium-term study. Int Endod J 2014;47:967–973.
- Dias MCR, Martins JNR, Chen A, Quaresma SA, Luis H, Carames J. Prognosis of indirect composite resin cuspal coverage on endodontically treated premolars and molars: an in vivo prospective study. J Prosthodont 2018;27:598–604.
- Edelhoff D, Beuer F, Schweiger J, Brix O, Stimmelmayr M, Guth JF. CAD/CAMgenerated high-density polymer restorations for the pretreatment of complex cases: a case report. Quintessence Int 2012;43:457–467.
- Edelhoff D, Sorensen JA. Tooth structure removal associated with various preparation designs for anterior teeth. J Prosthet Dent 2002;87:503–509.
- Edelhoff D, Sorensen JA. Tooth structure removal associated with various preparation designs for posterior teeth. Int J Periodontics Restorative Dent 2002;22:241–249.
- 18. Fan J, Xu Y, Si L, Li X, Fu B, Hannig M. Long-term clinical performance of composite resin or ceramic inlays, onlays, and overlays: a systematic review and meta-analysis. Oper Dent 2021;46:25–44.
- Fathy H, Hamama HH, El-Wassefy N, Mahmoud SH. Clinical performance of resin-matrix ceramic partial coverage restorations: a systematic review. Clin Oral Investig 2022;26:3807–3822.
- Feierabend S, Halbleib K, Klaiber B, Hellwig E. Laboratory-made composite resin restorations in children and adolescents with hypoplasia or hypomineralization of teeth. Quintessence Int 2012;43:305–311.
- 21. Fennis WM, Kuijs RH, Roeters FJ, Creugers NH, Kreulen CM. Randomized control trial of composite cuspal restorations: five-year results. J Dent Res
- Ferrini F, Sannino G, Chiola C, Cappare P, Gastaldi G, Gherlone EF. Influence of intra-oral scanner (I.O.S.) on the marginal accuracy of CAD/CAM single crowns. Int J Environ Res Public Health 2019;16:544.
- Guess PC, Vagkopoulou T, Zhang Y, Wolkewitz M, Strub JR. Marginal and internal fit of heat pressed versus CAD/CAM fabricated all-ceramic onlays after exposure to thermo-mechanical fatigue. J Dent 2014;42:199–209.
- Guth JF, Almeida ESJS, Beuer FF, Edelhoff D. Enhancing the predictability of complex rehabilitation with a removable CAD/CAM-fabricated long-term provisional prosthesis: a clinical report. J Prosthet Dent 2012;107:1–6.
- Haddadi Y, Bahrami G, Isidor F. Effect of software version on the accuracy of an intraoral scanning device. Int J Prosthodont 2018;31:375–376.
- Hahn B, Krastl G, Halbleib K, Soliman S. Management of a patient with hypomineralized teeth from the mixed to permanent dentition stage a case report with 6-year follow-up. J Adhes Dent 2020;22:455–463.
- Hakmi A, Dashash M. Direct or indirect composite for restoring permanent first molars affected by Molar Incisor Hypomineralisation (MIH): a randomized clinical controlled trial. BDJ Open 2023;9:37.

- Haralur SB, Alqahtani AM, Shiban AS, Alattaf ZM, Chaturvedi S, AlQahtani SM, Alqahtani NM. Influence of different surface treatment on bonding of metal and ceramic Orthodontic Brackets to CAD-CAM all ceramic materials. BMC Oral Health 2023;23:564.
- Hassan SA, Beleidy M, El-Din YA. Biocompatibility and surface roughness of different sustainable dental composite blocks: comprehensive in vitro study. ACS Omega 2022;7:34258–34267.
- Hickel R, Peschke A, Tyas M, Mjor I, Bayne S, Peters M, et al. FDI World Dental Federation – clinical criteria for the evaluation of direct and indirect restorations. Update and clinical examples. J Adhes Dent 2010;12:259–272.
- Hickel R, Peschke A, Tyas M, Mjor I, Bayne S, Peters M, et al. FDI World Dental Federation - clinical criteria for the evaluation of direct and indirect restorations. Update and clinical examples. J Adhes Dent 2010;12:259–272.
- Huanca Ghislanzoni L, Jonasson G, Kiliaridis S. Continuous eruption of maxillary teeth and changes in clinical crown length: a 10-year longitudinal study in adult women. Clin Implant Dent Relat Res 2017;19:1082–1089.
- Iseri H and Solow B. Continued eruption of maxillary incisors and first molars in girls from 9 to 25 years, studied by the implant method. Eur J Orthod 1996:18:245–256.
- 34. Ivoclar Vivadent. SR Adoro User Manual. 2008:106.
- Klink A, Groten M, Huettig F. Complete rehabilitation of compromised full dentitions with adhesively bonded all-ceramic single-tooth restorations: long-term outcome in patients with and without amelogenesis imperfecta. J Dent 2018:70:51–58.
- Krämer N, Rudolph H, Garcia-Godoy F and Frankenberger R. Effect of thermomechanical loading on marginal quality and wear of primary molar crowns. Eur Arch Paediatr Dent 2012;13:185–190.
- Kricheldorf F, Bueno CRS, Amaral WDS, Junior JFS, Filho HN. Analysis of vertical marginal discrepancy in feldspathic porcelain crowns manufactured with different CAD/CAM systems: closed and open. Eur J Dent 2018;12:123–128.
- Kurt A, Cilingir A, Bilmenoglu C, Topcuoglu N, Kulekci G. Effect of different polishing techniques for composite resin materials on surface properties and bacterial biofilm formation. J Dent 2019;90:103199.
- Lempel E, Gyulai S, Lovasz BV, Jeges S, Szalma J. Clinical evaluation of lithium disilicate versus indirect resin composite partial posterior restorations – a 7.8-year retrospective study. Dent Mater 2023;39:1095–1104.
- Maeder M, Pasic P, Ender A, Ozcan M, Benic GI, Ioannidis A. Load-bearing capacities of ultra-thin occlusal veneers bonded to dentin. J Mech Behav Biomed Mater 2019;95:165–171.
- Magne P, Schlichting LH, Maia HP, Baratieri LN. In vitro fatigue resistance of CAD/CAM composite resin and ceramic posterior occlusal veneers. J Prosthet Dopt 2010:104:149-157
- Malik J, Rodriguez J, Weisbloom M, Petridis H. Comparison of accuracy between a conventional and two digital intraoral impression techniques. Int J Prosthodont 2018;31:107–113.
- Monaco C, Bortolotto T, Arena A, Krejci I. Restoring nonvital premolars with composite resin onlays: effect of different fiber-reinforced composite layers on marginal adaptation and fracture load. J Adhes Dent 2015;17:567–574.
- Mourouzis P, Andreasidou E, Samanidou V, Tolidis K. Short-term and longterm release of monomers from newly developed resin-modified ceramics and composite resin CAD-CAM blocks. J Prosthet Dent 2020;123:339–348.
- Mourouzis P, Vladitsi M, Nikolaou C, Kalogiouri NP, Samanidou V, Tolidis K. Monomers release from direct and indirect resin-based restorations after immersion in common beverages. Polymers (Basel) 2022;14:5158.
- Patussi AFC, Ramacciato JC, da Silva JGR, Nascimento VRP, Campos DES, de Araujo Ferreira Munizz I, de Souza GM and Lima RBW. Preheating of dental composite resins: a scoping review. J Esthet Restor Dent 2023;35:646–656.

- Putzeys E, Vercruyssen C, Duca RC, Saha PS, Godderis L, Vanoirbeek J, et al. Monomer release from direct and indirect adhesive restorations: a comparative in vitro study. Dent Mater 2020;36:1275–1281.
- Saab RC, da Cunha LF, Gonzaga CC, Mushashe AM, Correr GM. Micro-CT analysis of Y-TZP copings made by different CAD/CAM systems: marginal and internal fit. Int J Dent 2018;2018:5189767.
- Sampaio F, Ozcan M, Gimenez TC, Moreira M, Tedesco TK, Morimoto S. Effects of manufacturing methods on the survival rate of ceramic and indirect composite restorations: a systematic review and meta-analysis. J Esthet Restor Dent 2019;31:561–571.
- Saratti CM, Scotti N, Comba A, Bijelic-Donova J, Suchy T, Abdelaziz M, Leprince JG, Rocca GT. Exploring the influence of placing bi-directional E-glass fibers as protective layer under a CAD-CAM resin composite on the fracture pattern. Dent Mater 2023;39:986–993.
- Schlichting LH, de Andrada MA, Vieira LC, de Oliveira Barra GM, Magne P. Composite resin reinforced with pre-tensioned glass fibers. Influence of prestressing on flexural properties. Dent Mater 2010;26:118–125.
- Schlichting LH, Maia HP, Baratieri LN, Magne P. Novel-design ultra-thin CAD/ CAM composite resin and ceramic occlusal veneers for the treatment of severe dental erosion. J Prosthet Dent 2011;105:217–226.
- Schlichting LH, Resende TH, Reis KR, Raybolt Dos Santos A, Correa IC, Magne P. Ultrathin CAD-CAM glass-ceramic and composite resin occlusal veneers for the treatment of severe dental erosion: an up to 3-year randomized clinical trial. J Prosthet Dent 2022;128:158.e1–158.e12.
- Skorulska A, Piszko P, Rybak Z, Szymonowicz M, Dobrzynski M. Review on polymer, ceramic and composite materials for CAD/CAM indirect restorations in dentistry-application, mechanical characteristics and comparison. Materials (Basel) 2021:14:1592.
- Soliman S, Meyer-Marcotty P, Hahn B, Halbleib K, Krastl G. Treatment of an adolescent patient with dentinogenesis imperfecta using indirect composite restorations – a case report and literature review. J Adhes Dent 2018;20:345–354.
- Thordrup M, Isidor F, Horsted-Bindslev P. A prospective clinical study of indirect and direct composite and ceramic inlays: ten-year results. Quintessence Int 2006;37:139–144.
- Vagropoulou GI, Klifopoulou GL, Vlahou SG, Hirayama H, Michalakis K. Complications and survival rates of inlays and onlays vs complete coverage restorations: a systematic review and analysis of studies. J Oral Rehabil 2018;45:903–920.
- Valentim FB, Moreira KMS, Carneiro VC, do Nascimento LJ, Colares V, Imparato JCP. Cost-effectiveness and acceptance in children and parents of the hall technique: systematic review of clinical trials. J Contemp Dent Pract 2023;24:1016–1025.
- Wirsching E. Therapiekonzepte zur Behandlung der Amelogenesis imperfecta vom Kindes- bis zum Erwachsenenalter. Quintessenz Zahnmedizin 2014: 1327–1338.
- Wirsching E. Restaurationen mit faserverstärkten Kompositen und deren Einsatzgebiete. Quintessenz Zahnmedizin 2019:258–269.
- Yang H, Yang S, Attin T, Yu H. Effect of acidic solutions on the surface roughness and microhardness of indirect restorative materials: a systematic review and meta-analysis. Int J Prosthodont 2023;36:81-90.
- Zagdwon AM, Fayle SA, Pollard MA. A prospective clinical trial comparing preformed metal crowns and cast restorations for defective first permanent molars. Eur J Paediatr Dent 2003;4:138–142.
- Zhi L, Bortolotto T, Krejci I. Comparative in vitro wear resistance of CAD/CAM composite resin and ceramic materials. J Prosthet Dent 2016;115:199–202.

doi: 10.3290/j.jad.b5825410 273